

Assessment of ameloblastoma cases with Demographic characteristics and histopathological variation

Hafiza Shahzadi Maryam¹, Sofia Haider durani², Sana Salam³, Rabia Alamgeer⁴, Ehsan ur Rehman⁵

Department of Pathology, Peshawar Medical college, Peshawar

Department of oral Pathology, sardar begum dental college Peshawar,

Department of Pathology, Pakistan institute of medical sciences (PIMS), Islamabad

Corresponding author: Hafiza Shahzadi Maryam, Department of pathology ,Frontier Medical College, Abbottabad

Abstract

Ameloblastoma is odontogenic tumour that arises within the jaws. Ameloblastoma classify as benign tumour, but it is locally invasive that cause significant morbidity if left untreated.

Aims: The aim of the study was to analyse the demographic and histopathological variations of ameloblastoma in northern Pakistani population by retrospectively correlate and determine diagnosed cases of ameloblastoma.

Materials and Methods: Histopathologic ally already diagnosed cases of ameloblastoma were retrieved from the past data of Department of Pathology. Total, 74 cases were segregated from 5 years record. The patients were divided as a (a) gender, (b) age group, (c) site of the lesion and (d) histopathological variations. These findings were collated with those available in the literature. This is retrospective study, mean and standard deviation was calculated.

Results: Among 74 patients, 37 (50%) were male and 37 (50%) were female. A maximum number of cases (62 of 74) of ameloblastoma were found in the third to fifth decades of life. Mandible was commonly involved (63 cases out of 74), Follicular variety was found in 66% followed by plexiform 16% follow by unicyclic 14% then acanthomata's 3 % and mixed 1%. The age range was 34.97 ± 15.55

Conclusions: These data may present as guideline on occurrence of different histopathological types of ameloblastoma in northern Pakistani population and guidance with other similar studies conducted in other geographic population.

Key Words: Ameloblastoma, benign, demography, histopathological.

Introduction: Ameloblastoma is an odontogenic tumour with variable histological patterns and clinical characteristics ¹. Cystic lesions that occur in the jaw bones and been classified in distinct ways according to different bases, e.g., embryologic origin, aetiology, clinical and morphological features. A true or

epithelial cyst is defined as a cavity which is entirely or partially bordered by an epithelium lining containing fluid or semi-fluid material is referred to as a true or epithelial cyst. The World Health Organization (WHO) has classified the epithelial cysts in jaw into odontogenic and non-odontogenic cysts.² The relative frequency of mandible to maxilla is reported to be varying from 80 – 20% to 99 – 1%. In the mandible majority of ameloblast MAs are found in the molar ramus region. The worldwide occurrence of ameloblastoma is 0.5 cases per million people per year⁴. The association of ameloblastoma with odontoma is well established and accepted, but the consensus group did not find it justified to separate them as a unit, they reappear as ameloblast MAs.⁵

The most widely used classification, based on clinical, radiological and morphological criteria divided ameloblastoma into the following categories⁶, Solid ameloblastoma, Unicystic ameloblastoma, Desmoplastic ameloblastoma, Peripheral ameloblastoma, Malignant ameloblastoma.

Although the WHO classification offered useful guidelines for management, there is a lack of A more current classification of odontogenic⁵ accurate terminology that restricts its diagnostic use tumours, including ameloblastoma, has recently been proposed⁶. Thus, the word 'multicyclic' adds little meaning except misperception to the word solid multicyclic ameloblastoma. Therefore, traditional lesions should merely be called conventional ameloblastoma' and the word solid/ multicyclic should be eliminated. In addition, the preponderance of plexiform ameloblastoma in the posterior maxilla is not a justification for distinguishing it as different entity since it is still a recognizable site of incidence for traditional ameloblastoma and can therefore be regarded as a histological category of traditional ameloblastoma. It was also suggested that the distinctive radiographic characteristics of desmoplastic ameloblastoma, distinct from other histological types / subtypes, should be a feature of demoplasia⁷. As such, desmoplastic ameloblastoma should clearly be noted for its distinct radiographic and clinical appearance.

The most prevalent ameloblastoma is the solid / multicyclic / conventional form, which accounts for around 91 percent of all cases of ameloblastoma. It's growing slowly and it's taking a benign path. Histologically, solid / multicyclic / conventional ameloblastoma has two separate histological patterns: follicular and plexiform. The follicular type shows proliferating epithelial odontogenic cells organized in islands, while the plexiform type shows epithelial cells arranged in continuous anastomosing row. It is not rare for an ameloblastoma to exhibit all histological trends. In addition to these two histological forms, cystic, granular, acanthomata's, spindle cell, basal cell, clear cell and other microscopic subtypes have been identified. Unicystic ameloblastoma is the second most prevalent ameloblastoma and accounts for approximately 5–

15 percent of all cases⁸. It is most often found in younger patients with an average age of 26.1 years, and its primary site is the posterior mandible, often present as an asymptomatic swelling⁹

The bulk of unicystic ameloblast MAs resemble dental cysts due to their involvement with an unbroken tooth. The WHO classification¹⁰, and the more recent recommendations⁷ recognize two major histopathological forms of luminal and mural unicystic ameloblastoma. The luminal version reveals a cystic pattern lined with an ameloblastomatous epithelium that protrudes into the lumen as plexiform proliferations that appear like an intraluminal subtype. The wall variant reveals either the follicular or the plexiform configuration of the epithelial ameloblastomatous cells within the cystic wall. It is not rare for both variants to be found in the same ameloblastoma lesion.

The study was aimed to find such differences in distribution using different demographic parameters of this tumor in Northern Pakistani population and to compare the findings of this study with those available in similar literature.

Materials and Methods: The present study was conducted in the department of Pathology of Peshawar Medical college and Pakistan institute of medical sciences Islamabad. This study consists of 74 cases of ameloblastoma of both genders. The inclusion criteria were cases within specified age group. Exclusion criteria were cases with poor radiographs or with indefinite diagnosis. The protocol was approved from ethical committee of institutional before the commencement of study. General demographic characteristics such as age, gender, name etc was recorded in case history performa. Other factors such as anatomical location and histopathological type etc. were also recorded. Type of treatment was also recorded. Patients were followed up regularly. Results obtained were tabulated on Microsoft excel sheet and subjected to statistical analysis. P value < 0.05 was considered as statistically significant.

Results Male patients accounted for 37 (50%) and female patients accounted for 37 (50%), as well as male to female ratio of 1:1. Their age ranged from 5 to 80 years old (table 1), with a mean of 34.9±15.5 years while follicular 35.3±14, plexiform 31.0± 16, unicystic 31.9 ± 8, achanthomatous 42.2 ±15.5 (table 3). Male patients accounted for 15 (40.5%) and female patients accounted for 22 (59.5%).

The mandible was the most common location for tumours, accounting for 85.14 % (63) of all cases, 9 cases of maxilla (12.16%), hard plate and alveolar bone 1 case each (1.35%), out of 49 cases follicular ameloblastoma 42 cases of in mandible, 5 in maxilla 1 in hard plate, 1 in alveolar bone, maxilla cases, 12 cases of plexiform 9 in mandible, 3 in maxilla, while 10 cases of unicyclic 9 in mandible 1 in maxilla, then acanthomata's 2 in mandible and mixed 1 case in mandible (table 2). Gender Distribution.



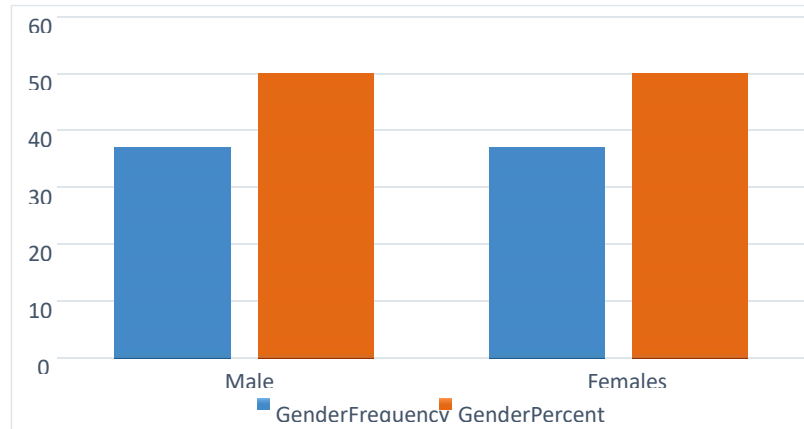

Types of tumours

Among 74 cases follicular type 49(66%) patients, plexiform 12(16%) , unicyclic 10(14%) then acanthomata's in 02 (3%) and mix 1 (1%)

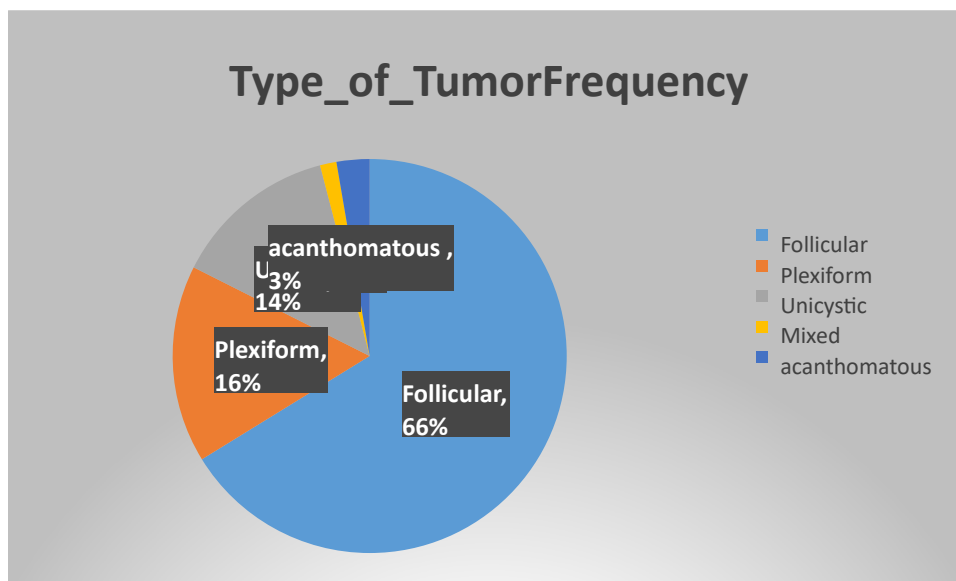

Table 1: Distribution of histological subtypes based upon age of subject

S.No	Types	0-10	11-20	21-30	31-40	41-50	51-60	<60
1	Follicular	01	07	15	05	10	08	02
2	Plexiform	00	02	04	04	00	03	00
3	Unicystic	00	01	04	02	02	01	00
4	Acanthomatous	00	00	01	00	00	01	00
5	Mixed	00	00	01	00	00	00	00
	Total	01	10	25	11	12	13	02

Table 2: Histological subtypes as per different Anatomical location

S.No	Types	Maxilla	Mandible	Hard palate	Alveolar bone
1	Follicular	05	42	01	01

2	Plexiform	03	09	00	00
3	Unicystic	01	09	00	00
4	Acanthomatous	00	02	00	00
5	Mixed	00	01	00	00
	Total	09	63	01	01
	Percentage	12.16 %	85.14 %	1.35 %	1.35 %

Table 3 Histological types and age of the patient (n=74)

S.No	Types	Number of cases	Mean Age	Standard deviation
1	Follicular	49	35.3542	308.49
2	Plexiform	12	31.0833	15.232
3	Unicystic	10	31.909	13.133
4	Acanthomatous	02	42.5	15.5
5	Mixed	01	-	-
	Total	74	34.972	15.552

Interpretation & discussion

Ever since the time period “Adamantinoma” was coined by Mallassez, controversy has prevailed as to the most appropriate shape of remedy to save the recurrence of lesion. The time period ameloblastoma become coined by using Ivey and Churchill.⁴ Ameloblast MAs account for 1% of benign tumors and cysts of the jaw prevalence is expected to be 0 .five instances consistent with million individual years worldwide¹¹. Historically, Ameloblastoma has been recognized for over a century and a half. Its early detection is likely due to its frequency, persistent local development, and capacity to generate noticeable deformity prior to major debilitation. Recurrence, particularly following conservative therapy, has greatly raised awareness of this lesion.¹²

In the present study, out of 74 cases, males were 37 and females were 37 Which is According to several studies, There was equal gender distribution of 50 (50%) male and 50 (50%) female with a ratio of 1:1¹⁶,(in Nigeria),Ameloblastoma occurs with equal frequency in men and women,^{13,14,15}, while slightly different from that in studies in Malaysia, South Korea, and China (male-to-female ratio 1.4:1).¹⁷⁻¹⁹

In the present study the commonest age group of occurrence of ameloblastoma was second and third decade of life (40%) The age range was 34.97 ± 15.55 . These results were similar to other reported studies literature the commonest affected age group was 11 – 20 years with a mean age of 33.3 years²⁵, Considering all the 74 cases in the current study, the commonest affected age group was 21 – 30 years with a mean age of 34.9 years. This finding is in agreement those reported in all these studies on ameloblastoma reviewed Tawfik et al., 2010 Egypt 34 cases Mean age: 34.5 years²⁹, Selvamani M and Kamrujjaman M et al in their studies analyzed 153 and 62 cases and found that the commonest affected age group was 11-20 and 20- 30 years respectively. 23,24. In different studies on cystic jaw lesions by Kamrujjaman M et al⁴, Monteiro L et al⁷, Rao K et al⁸, UrrutiaNunez S et al⁹, Avelar RL et al¹⁰ and Aleem B et al¹¹, the mean ages were 28.06, 34.0, 42.0, 42.0, 28.9 and 29.6 years respectively.

In this study, the follicular type of ameloblastoma was the most common histologic variant seen in 49 patients, followed by plexiform 12 followed by unicystic 10 then acanthomatous in 02 each, and mix in 1 patient, which is similar reports from Nigeria, they observe the follicular type of ameloblastoma was the most common histologic variant, followed by the mixed variant.²⁰ This is similar to the findings of Simon et al.'s study conducted in Tanzania, which found that the follicular type was the most common histopathological pattern, accounting for 51.6%, followed by the plexiform pattern at 23.6%.²¹ However, a study done by Saghravanian et al. in Iran reported findings contrary to the present study and to several other related prior studies in which the plexiform pattern was the most common histopathological pattern at 46.4% followed by follicular (26.8%) and acanthomatous (7.1%).²²

The most frequent anatomical location of ameloblastoma was in the mandibular 85.14 % whereas maxillary area was affected in 12.16 %, Hard palate and 35 %, alveolar bone 1.35 % of the cases , This figure is comparable with 87.3 % reported in a Korean Study²⁶, 87.8 % in a Sri Lankan series,¹⁶ 93.0 % in a US data²⁷, A study reported in india ,27 cases (81.66%) of intraosseous ameloblastomas were encountered in the mandible²⁸

These data may serve as baseline information on occurrence of various histopathological types of ameloblastoma in northern Pakistani population and helps comparing it with other similar studies conducted in different geographic population.

Conclusion

The study results shows most commonest age for prevalence of ameloblastoma was second and third decades of life, Age ranged from 5 to 80 years old. Male and female ratio being 1:1 mandible was the most affected site. The most common histological variant in this study was follicular ameloblastoma. The age range was 34.97 ± 15.55 . The mandible was the most common location for tumors, accounting for 85.14 % (63) of all cases 9 cases of maxilla (12.16%), hard plate and alveolar bone 1 case each (1.35%). **Financial support and sponsorship**

Nil.

Conflicts of interest

There are no conflicts of interest.

References

1. Masaaki, Kawamura, Nobuo, Inoue, Ichizo, Kobayashi, Ahmed M. Dredging Method-A New Approach for the Treatment of Ameloblastoma. Asian journal Oral Maxillofacial Surgery 1991; 3; 81-88.
2. Neville BW, Damm DD, Allen CM, Chi AC. Odontogenic cysts and tumors. In: Oral and Maxillofacial Pathology. 4th ed. St Louis: Elsevier; 2016. pp 632–89.
3. (Giraddi GB, Bimleshwar SC, Singh C, Garg V, Anusha JS. Ameloblastoma—series of 7 treated cases—and review of literature. Arch Oral Sci Res. 2011;1:152-5.
4. Brown NA, Betz BL. Ameloblastoma: a review of recent molecular pathogenetic discoveries. Biomarkers in cancer. 2015 Jan;7:BIC-S29329.
5. Wright JM, Vered M. Update from the 4th edition of the World Health Organization classification of head and neck tumours: odontogenic and maxillofacial bone tumors. Head and neck pathology. 2017 Mar;11:68-77.
6. Rastogi S, Nijhawan S, Modi M, Kumar A, Aslam N, Lstheef F. Radiolucent-radiopaque lesion in the mandible—a novel diagnostic approach. J Clin Diagn Res. 2010;4:2300-7.
7. Wright JM, Odell EW, Speight PM, Takata T. Odontogenic tumors, WHO 2005: where do we go from here?. Head and neck pathology. 2014 Dec;8:373-82.
8. Dhanuthai K, Chantarangsu S, Rojanawatsirivej S, Phattarataratip E, Darling M, Jackson Boeters L, Said-Al-Naief N, Shin HI, An CH, Hong NT, An PH. Ameloblastoma: a multicentric study. Oral surgery, oral medicine, oral pathology and oral radiology. 2012 Jun 1;113(6):782-8.
9. Bansal S, Desai RS, Shirsat P, Prasad P, Karjodkar F, Andrade N. The occurrence and pattern of ameloblastoma in children and adolescents: an Indian institutional study of 41 years and review of the literature. International journal of oral and maxillofacial surgery. 2015 Jun 1;44(6):725-31.

10. Sciubba, J., Eversole, L., & Slootweg, P. J. Ameloblastoma. In *World Health organization pathology and genetics of head and neck tumours* IARC Press Lyon. 2005 (pp. 283-289).
11. Thuckanaickenpalayam Ragunathan Y, Keniyan Kumar S, Janardhanam D, Ravi A, Santhanam V, Ramdas MN. Prevalence and Epidemiological Profile of Ameloblastoma in India: A Systematic Review and Meta-Analyses. *Asian Pacific Journal of Cancer Prevention*. 2022 Nov 1;23(11):3601-10
12. Regezi JA, Sciubba JJ, 2009. Text book of Oral pathology: clinical-pathologic correlations. 5th addition, 261.
13. Robinson HBG. Ameloblastoma; a survey of three hundred and seventy nine cases from the literature. *Archive Pathology* 1937: 23; 831-843.
14. . Daramola JO, Ajagbe HA, Oluwasanmi JO. Ameloblastoma of the jaws in Nigerian children: a review of 16 cases. *Oral Surgery* 1975: 40;458-463.
15. Small LA, Waldron CA, 1955. Ameloblastoma of the jaws . *Oral Surgery Oral Medicine Oral Patholog* 1995: 8; 281-7
16. Nwoga MC. Fluid Aspirates of Ameloblastoma: Types, Prevalence, and Prognostic Relevance. *International Journal of Medicine and Health Development*. 2022 Oct;27(4).
17. Hong J, Yun PY, Chung IH, et al. Long-term follow up on recurrence of 305 ameloblastoma cases. *Int J Oral Maxillofac Surg*. 2007;36:283-288.
18. Jing W, Xuan M, Lin Y, et al. Odontogenic tumours: a retrospective study of 1642 cases in a Chinese population. *Int J Oral Maxillofac Surg*. 2007;36:20-25.
19. Siar CH, Lau SH, Ng KH. Ameloblastoma of the jaws: a retrospective analysis of 340 cases in a Malaysian population. *J Oral Maxillofac Surg*. 2012;70:608-615
20. Ladeinde AL, Ogunlewe MO, Bamgbose BO, Adeyemo WL, Ajayi OF, Arotiba FT, Akinwande JA. Ameloblastoma: analysis of 207 cases in a Nigerian teaching hospital. *QUINTESSENCE INTERNATIONAL-ENGLISH EDITION*-. 2006 Jan 1;37(1):69.

21. E.N.M. Simon, M.A.W. Merckx, E. Vuhahula, D. Ngassapa, P.J.W. Stoelinga, A 4-year prospective study on epidemiology and clinicopathological presentation of odontogenic tumors in Tanzania. *Oral Surgery Oral Med Oral Pathol Oral Radiol Endodontol*, 99 (5) (2005), pp. 598-602
22. N. Saghravanian, J. Salehinejad, N. Ghazi, M. Shirdel, M. Razi, A 40-year retrospective clinicopathological study of ameloblastoma in Iran, *Asian Pac J Cancer Prev APJCP*, 17 (2) (2016), pp. 619-623
23. Selvamani M, Donoghue M, Basandi PS. Analysis of 153 cases of odontogenic cysts in a South Indian sample population: a retrospective study over a decade. *Brazilian oral research*. 2012;26:330-4. <https://doi.org/10.1590/S1806-83242012005000007>
24. . Kamrujjaman M, Hasan S, Khan AD, Noor H, Hasnat A. Clinicopathological Evaluation of Odontogenic Jaw Cysts. *Update Dent. Coll. J*. 2015; :30-9
25. Ghosh A, GhartiMagar D, Thapa S, Talwar OP. Histopathological subtypes and demographic profile of Cystic jaw lesions-A hospital based study. *Journal of Pathology of Nepal*. 2019 Apr 3;9(1):1445-9.
26. Kim SG, Jang HS. Ameloblastoma: a clinical, radiographic, and histopathologic analysis of 71 cases. *Oral Surg Oral Med Oral Pathol Oral Radiol Endod* 2001;91:649-53
27. Buchner A, Merrell PW, Carpenter WM. Relative frequency of central odontogenic tumors: a study of 1,088 cases from Northern California and comparison to studies from other parts of the world. *J Oral Maxillofac Surg* 2006;64:1343-52
28. Malik AH, Andrabi SW, Shah AA, Najjar AL, Hassan S. Ameloblastoma: a clinicopathological retrospective study. *IOSR-JDMS*. 2018;17:30-2.
29. Tawfik MA, Zyada MM. Odontogenic tumors in Dakahlia, Egypt: analysis of 82 cases. *Oral Surg Oral Med Oral Pathol Oral Radiol Endod*. 2010;109:e67-73.